

Courtesy of : Dr. Ryabuchin Vitaly
NSI Sklifosovskogo, Russia
Stent Used: Aneugraft 4.0x18
Date: 16/7/09

Case Description: Neurological Aneurism

- Patient info: 58 years old, Female, Non smoking
- Other Disease: Hypertention.
- Aneurysm type: Saccular. Location: ICA Ophthalmic, Ruptured on 23/03/09.



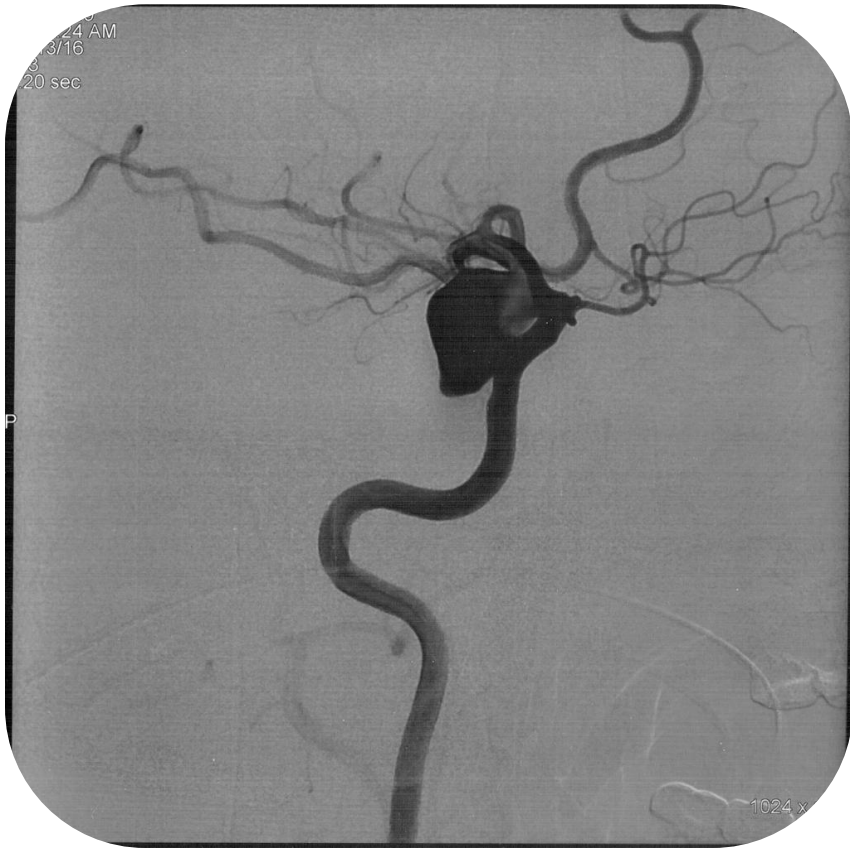

Pre Intervention



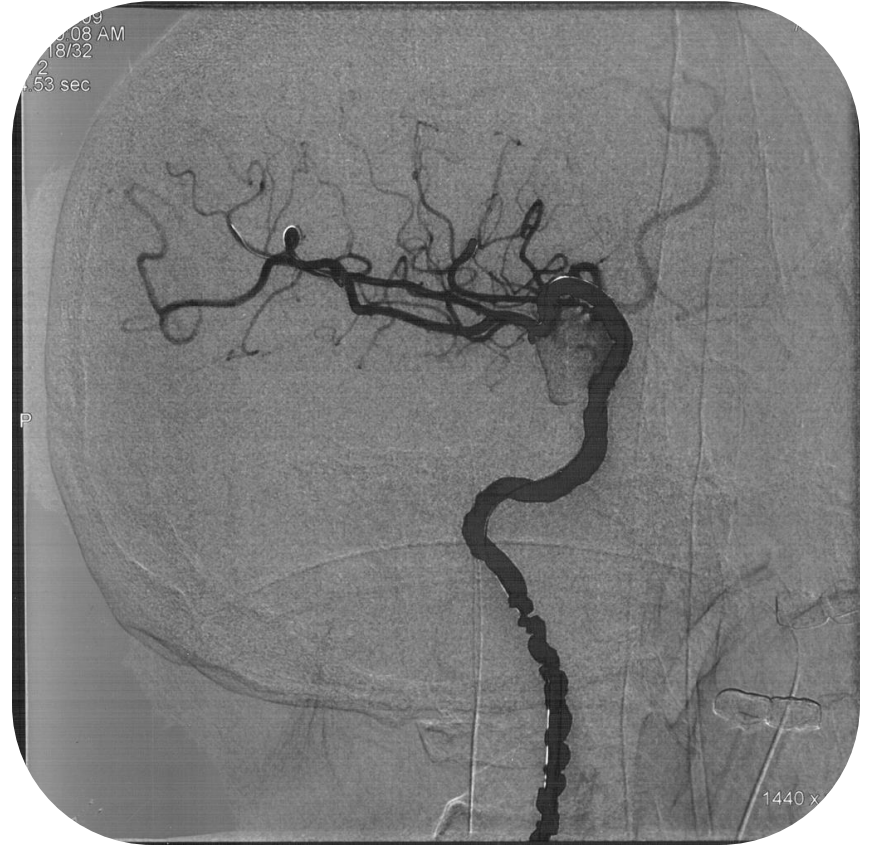

Post Intervention