

**Courtesy of : Dr. Sergey Yakovlev
Russian Academy of Medical Sciences
Stent Used: Aneugraft**

Case Description: Brain Aneurism

➤ Large Aneurysm in the ICA, way below ophthalmic artery and Anterior carotid artery. CHIC CHAC



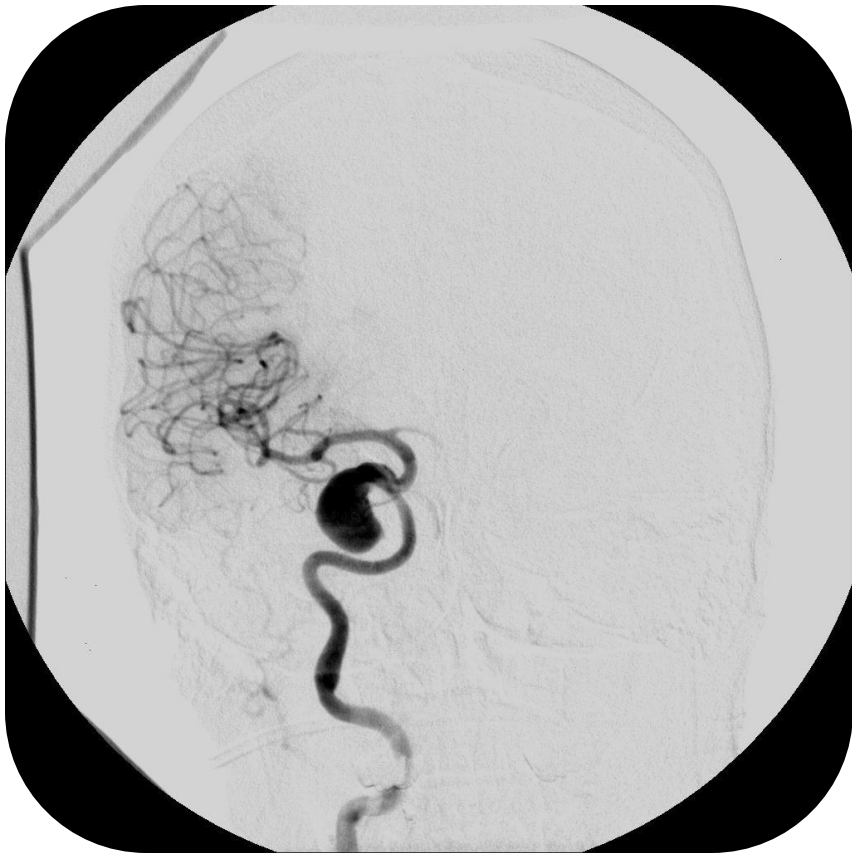

Pre Intervention



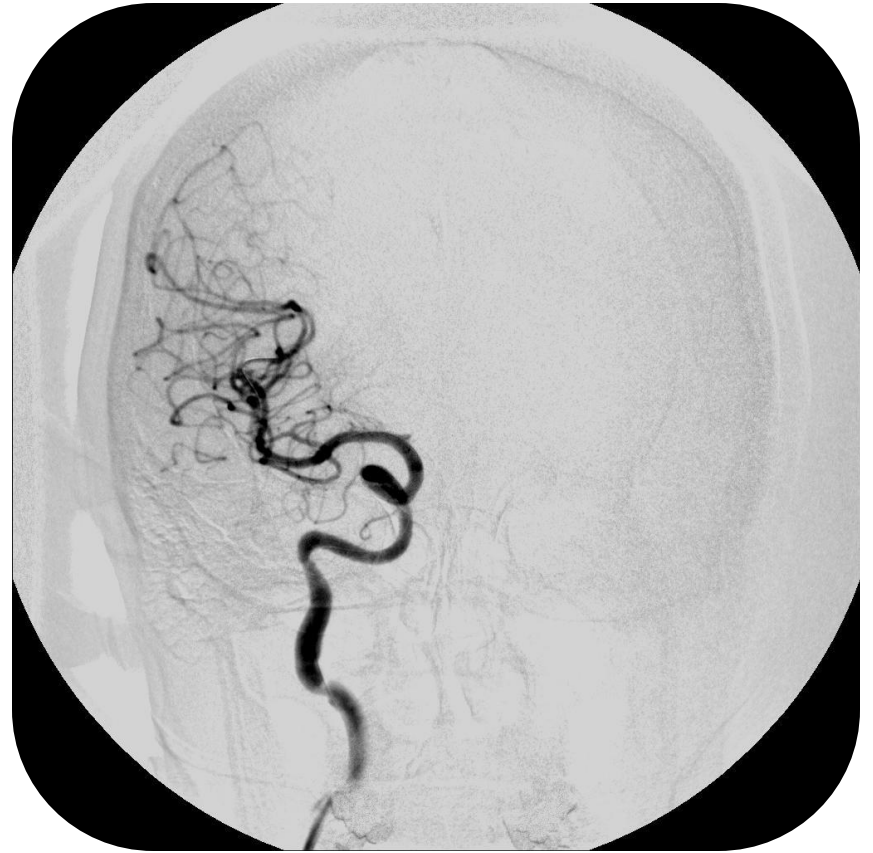

Post Intervention