

**Courtesy of : Dr. Shimon Maimon
Tel Aviv Sourasky Medical Center
Stent Used: Aneugraft**

Case Description: Lt. Carotid Dissection and emboli in distal ICA

- An acute event: Lt. Carotid Dissection and emboli in distal ICA and M1&2 segment.
- Patient recovered at 48 hours, NIHSS-4



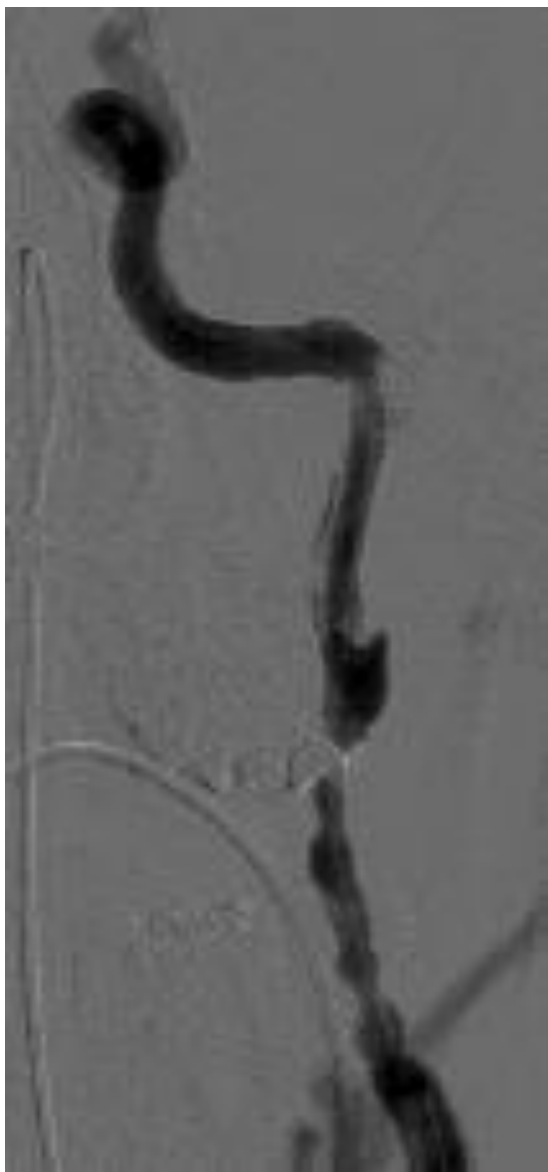

Pre PCS



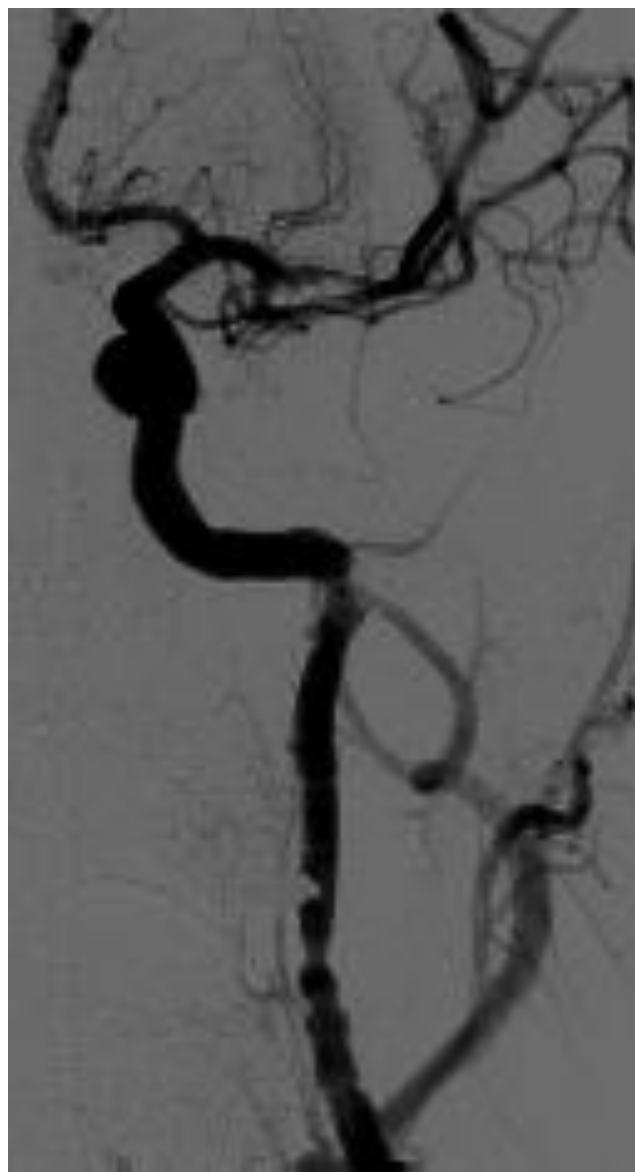

Post PCS



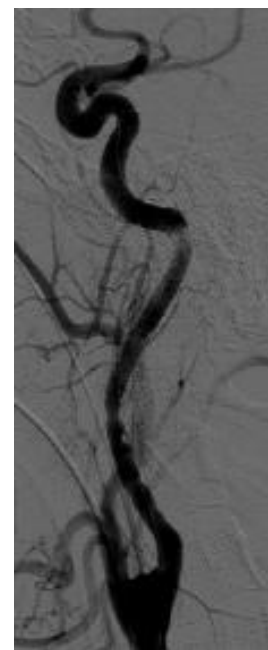

48 hours